

Published by Al-Nahrain College of Medicine ISSN 1681-6579 Email: iraqijms@colmed-alnahrain.edu.iq http://www.colmed-alnahrain.edu.iq

# **Coccidioidal Meningitis: Case Report**

Azhar A.F. Al-Attraqchi<sup>1</sup> MSc PhD, Jabbar S. Hassan<sup>1</sup> MSc, Ameer S.H. Hadi<sup>2</sup> FIBMS

<sup>1</sup>Dept. Microbiology, College of Medicine, Al-Nahrain University, <sup>2</sup>Section of Neurology, Dept. of Medicine, Baghdad Teaching Hospital, Baghdad, Iraq.

## **Abstract**

Coccidioidomycosis is caused by the dimorphic fungi of the genus *Coccidioides* (*C. immitis* and *C. posadasii*), which are endemic in desert regions of the southwestern United States, and Central and South America. Meningitis is the most lethal complication of coccidioidomycosis and thus is crucial to recognize. A 64 years old diabetic patient suffering from meningitis was studied. Cerebrospinal fluid (CSF) sample was collected by lumber puncture technique under aseptic conditions from female patients who admitted to Baghdad City hospital, conventional methods included cell count and differentiation, biochemical analysis, staining and culturing of CSF sample was applied. CSF smear with lactophenol cotton blue, revealed a typical picture of Coccidioidis spp. This is the first case reported in Iraq. In conclusion, fungal meningitis should be included as one of the most causes in chronic meningitis in Iraq.

**List of abbreviations:** DM= diabetes mellitus, CSF = cerebrospinal fluid, CT scan = computerized tomography scan, WBC = white blood cells, PMN = poly morphonuclear cells, TB = tuberculosis, SPP. = species, IV = intravenous.

## **Introductions**

Coccidioidomycosis is a disease result from the infections with dimorphic fungi called coccidioides which have ability to disseminated from cutaneous to other organs and the clinical entity was recognized by Wernicke and Posadas in Argentina in 1882 (1) soon after Rixford and Gilcrist was reported this disease in Calfornia (2). Coccidioidalmeningitis first recognized by Ophuls in 1905 (3) Evans (4) provided further description in 1909. Ryfkogel discovered the first patient complained from coccidiodal meningitis with hydrocephalus (5) Veterans Affairs Armed Forces initiate studies from 1955-1958 that includes the definitive description of coccidioidal meningitis from the pretherapy era (6).

This disease is mainly found in the Western Hemisphere, mainly in northwestern Mexico and southwestern United States. The incidence of the disease in the endemic area not known exactly but it relatively stable in the middle decades of the 20<sup>th</sup> century the reasons for that explained by population growth and migration and by increased the number of immunocompromised hosts, the absolute and relative frequency of primary disease and consequent dissemination have multiplied <sup>(7)</sup>.

The persons with Coccidioidal infections are mainly asymptomatic. Primary infections are almost universally to pulmonary and they manifest Influenza-like, pneumonic, and pleural presentations are the most common. If one takes into account the large number of asymptomatic infections, the dissemination is low. In high-risk, symptomatic patients, the dissemination rate can be >15% (8). Coccidioidesimmitis the first species was identified from the genus Coccidioidesbut in recent years Taylor et al. recognized a second species, Coccidioidesposadasii, which is a more common in Texas, Central and in South America, will the C. immitis is more common in California.

Both species are found in Arizona. The clinical manifestations between two species have no distinctions <sup>(9)</sup>.

The clinical presentation of coccidioidal meningitis is similar to the other form of meningitis, which included headache. Alteration in mental acuity, with or without fever, vomiting, nausea, and focal neurological deficits may be additional findings. Physical examination will reveal some degree of meningismus in ~50% of Gait abnormalities the cases. and focal neurologic deficits may be seen in a minority of cases (7).

Hydrocephalus is а late complication of coccidioidal meningitis. Initially, the hydrocephalus may dominate the clinical findings. In persons at risk for coccidioidal infection, hydrocephalus should always be considered a search for the underlying cause, including an evaluation for coccidioidomycosis (9) the lumber puncture for CSF samples requested for the diagnosis and management coccidioidal meningitis. The CSF parameters are almost always those typical of other chronic meningitides (7).

### Case report

A 64 years old diabetic woman with a history of allergic bronchitis at the last three years, she underwent corticosteroid injection during this period of time. Symptoms of meningitis such as fever, nausea, vomiting, and decreasing in mental acuity. She had a history of headaches in several weeks. On admission, her vital signs were as follow: Temperature was 37°C, PR was 80/min., respiratory rate was 15/min., and blood pressure was 110/70 mmHg. In physical examination, she had neck stiffness as well as positive Kernig's signs (positive when the thigh is bent at the hip and knee at 90 degree angles, and subsequent extension in the knee is painful (leading to resistance) and Brudzinski's signs (A positive Brudzinski's sign occurs when flexion of the neck causes involuntary flexion of the knee and hip). Physical examination of chest, heart, abdomen and extremities were normal. She was confused and disoriented to time, place and

persons. Cranial nerves examination and deep tendon reflexes were normal and plantar responses was normal. Brain CT scan was normal. CSF parameter reveals lymphocytosis, WBCs were 500, lymphocyte was 90%, PMN was 10%, Glucose was 30 mg/dl, concomitant blood sugar was 155 mg/dl, and a protein was 244 mg/dl. The patient underwent anti-TB treatment due to CSF analysis pattern that improve tuberculosis meningitis, and due to the endemicity of this disease in Iraq. The patient did not respond to anti- TB treatment. Lumber puncture was repeated for direct examination, CSF smear with lactophenol cotton blue, revealed typical picture of Coccidioidis spp. (Fig. 1).

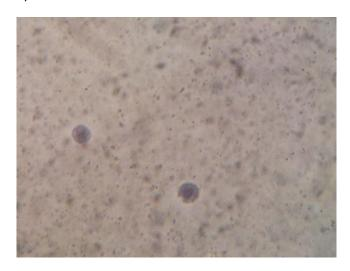

Fig. 1. Coccidioides spp. direct smear from CSF, stained with lactophenol cotton blue.

Magnification power (400X).

After diagnosis, the patient underwent antifungal therapy with IV Amphotericin B 50 mg/day for two weeks. The patient was cured and discharged from the hospital.

## **Discussion**

Coccidioides species one of the most common fungal agents of chronic meningitis in regions endemic with Coccidioidal. Occasionally, even short-term travel to endemic regions results in the acquisition of meningeal disease, so awareness of this complication of coccidioidomycosis is important even in non-endemic areas.

The prognosis depends on the early recognition and treatment of the disease, so it is important to be familiar with the varied clinical manifestations, risk factors associated with meningeal involvement, diagnostic challenges, and therapeutic modalities (10).

The most predisposing factors lead to develop coccidioidal meningitis is immunosuppressive drugs. History of exposure to C. immitis, a wide age range, and, in about one third, underlying conditions are noteworthy. Dissemination to the meninges usually occurs within the first few months although diagnosis is frequently delayed. Presenting symptoms and signs of coccidioidal meningitis are varied but signs of chronic meningitis or suggestion of hydrocephalus are prominent. Evidence of acute infection is with widespread even Diagnosis is usually made by demonstration of coccidioidal CF antibodies in the CSF although they are not found in all patients (11).

The first identified *Coccidioides* species was *Coccidioidesimmitis*. Recently, Taylor *et al*. <sup>(12)</sup> identified a second species, *Coccidioidesposadasii*. Meningitis is the most squeal form of dissemination and is found in nearly one-half of individuals with disseminated disease. Prior to the advent of anti-fungal treatment, death within a few months was nearly universal.

There are rare reports of survival for 2 years <sup>(13)</sup>. Most cases of dissemination, including cases of meningitis, occur within weeks to months after primary infection. Rare instances of meningitis presenting years after the original diagnosis of primary or other disseminated disease have been reported <sup>(14)</sup>. In this study CSF picture and the typical yeasty form of *Coccidioidis spp.* improved the infection with this causative agent.

#### References

 Chiller TM, Galgiani JN, Stevens DA. Coccidioidomycosis. Infect Dis Clin North Am. 2003; (1): 41-57.

- **2.** Rixford E, Gilchrist TC. Two cases of protozoan (coccidioidal) infection of the skin and other organs. Johns Hopkins Hosp Rep. 1896; 1: 209-68.
- **3.** Ophuls W. Coccidioidal granuloma. JAMA. 1905; 45: 1291-6.
- **4.** Evans N. Coccidioidal granuloma and blastomycosis in the central nervous system. J Infect Dis. 1909; 6: 523-36.
- 5. Di Giambenedetto S, Fabbiani M, Farina S. Coccidioidomycosis of cervical lymph nodes in an HIV-infected patient with immunologic reconstitution on potent HAART: a rare observation in a non-endemic area. Microbiol Infect Dis. 2012; 72: 185-7.
- Blair JE. Coccidioidal meningitis: update on epidemiology, clinical features, diagnosis, and management. Curr Infect Dis Rep. 2009; 11: 289-95.
- **7.** Fisher MC, Koenig GL, White TJ, et al. Pathogenic clones versus environmentally driven population increase: analysis of an epidemic of the human fungal pathogen *Coccidioidesimmitis*. J ClinMicrobiol. 2000; 38: 807-13.
- **8.** Price P, Murdoch DM, Agarwal U, et al. Immune restoration diseases reflect diverse immunopathological mechanisms. Clin Microbiol Rev. 2009; 22: 651-63.
- **9.** Ellis DH. Clinical mycology: The human opportunistic mycosis. 1st ed. Australia: Gillingham Printers Pty ltd; 1994. p. 40-8.
- 10. Mortimer RB, Libke R, Eghbalieh B, et al. Immune reconstitution inflammatory syndrome presenting as superior vena cava syndrome secondary to Coccidiodes lymphadenopathy in an HIV-infected patient. J Int Assoc Physicians AIDS Care (Chic). 2008; 7: 283-5.
- 11. Das R, McNary J, Fitzsimmons K, et al. Occupational coccidioidomycosis in California: outbreak investigation, respirator recommendations, and surveillance findings. J Occup Environ Med. 2012; 54(5): 564-71.
- **12.** Fisher MC, Koenig GL, White TJ, et al. Molecular and phenotypic description of Coccidioidesposadasii sp. previously recognized as the non-California population of *Coccidioidesimmitis*. Mycologia. 2002; 94: 73-84.
- **13.** Welsh O, Vera-Cabrera L, Rendon A, et al. A Coccidioidomycosis. J. Clin Dermatol. 2012; 30(6): 573-91.
- **14.** Johnson RH, Einstein HE. Coccidioidal meningitis. Clin Infect Dis. 2006; 42: 103-7.

Correspondence Dr. Azhar A.F. Al-Attraqchi E-mail: <u>tariq 963@yahoo.com</u> Received 25<sup>th</sup> Sep. 2013: Accepted 28<sup>th</sup> Aug. 2014